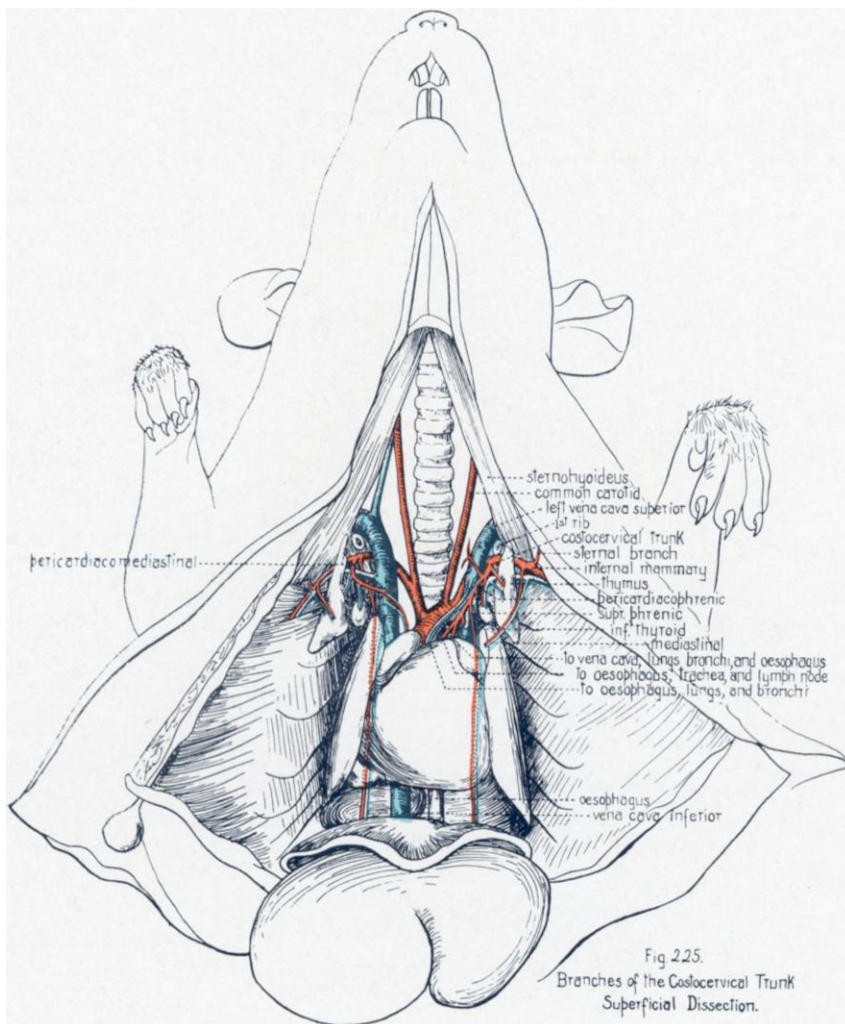
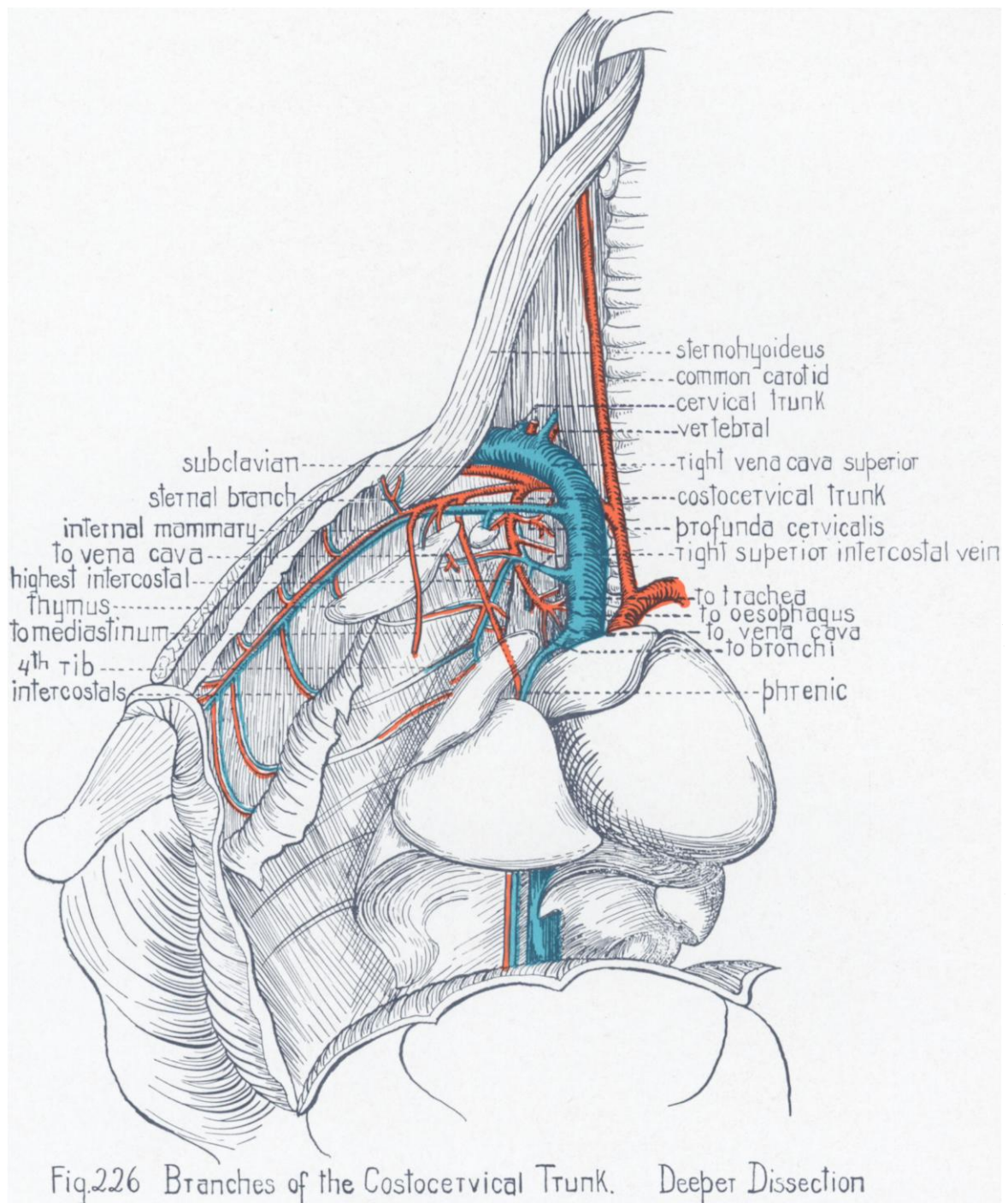








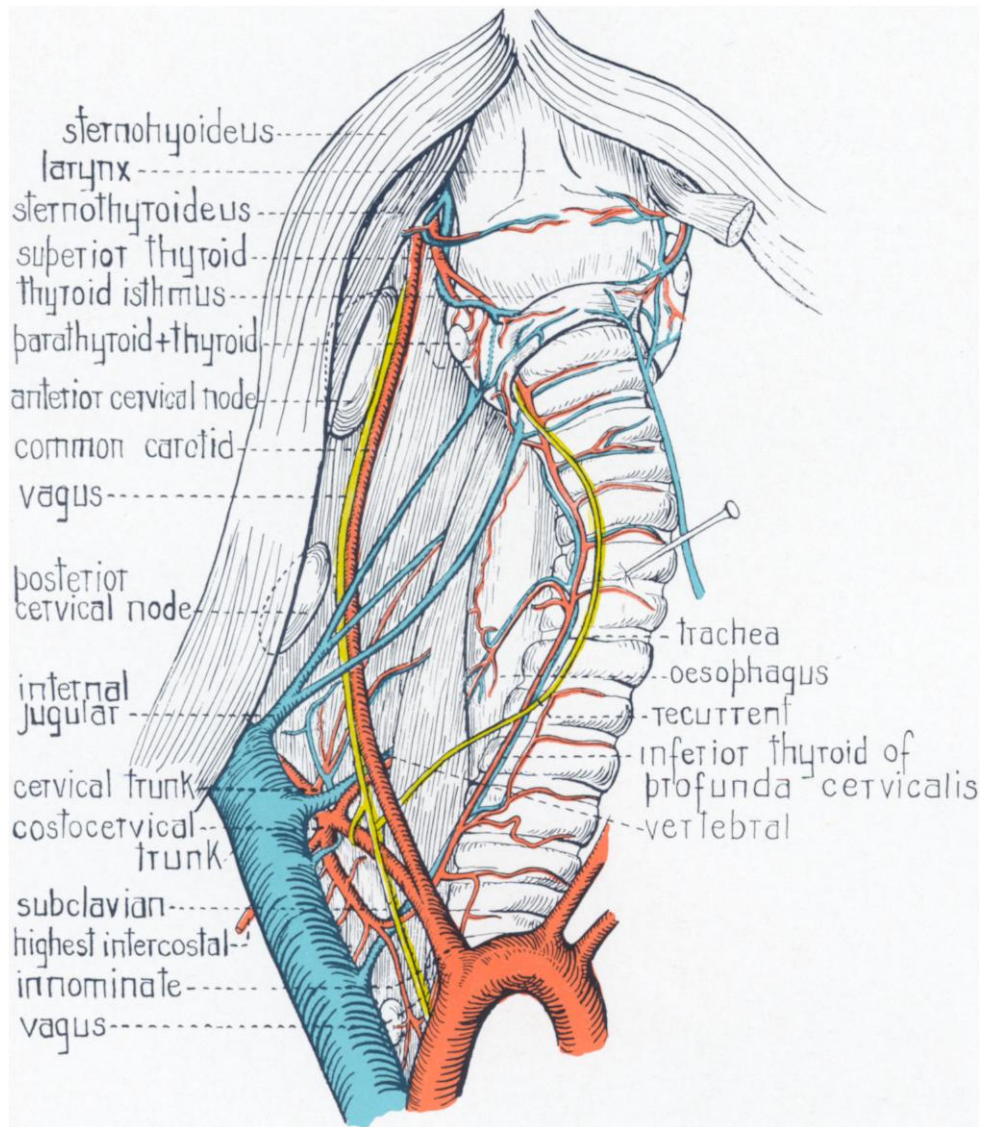


Fig.227. Trachea drawn to left side to show Inferior Thyroid Vessels.

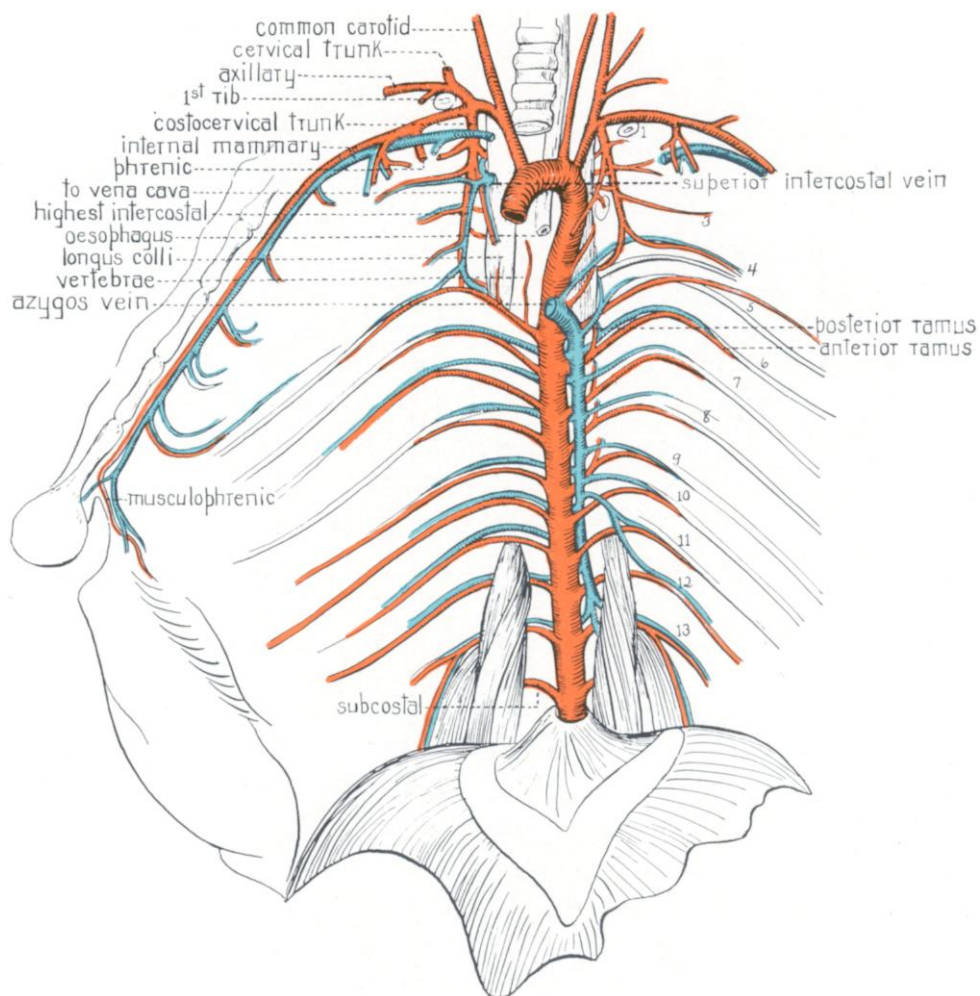

Fig.230. Intercostal Arteries, Intercostal and Azygos Veins





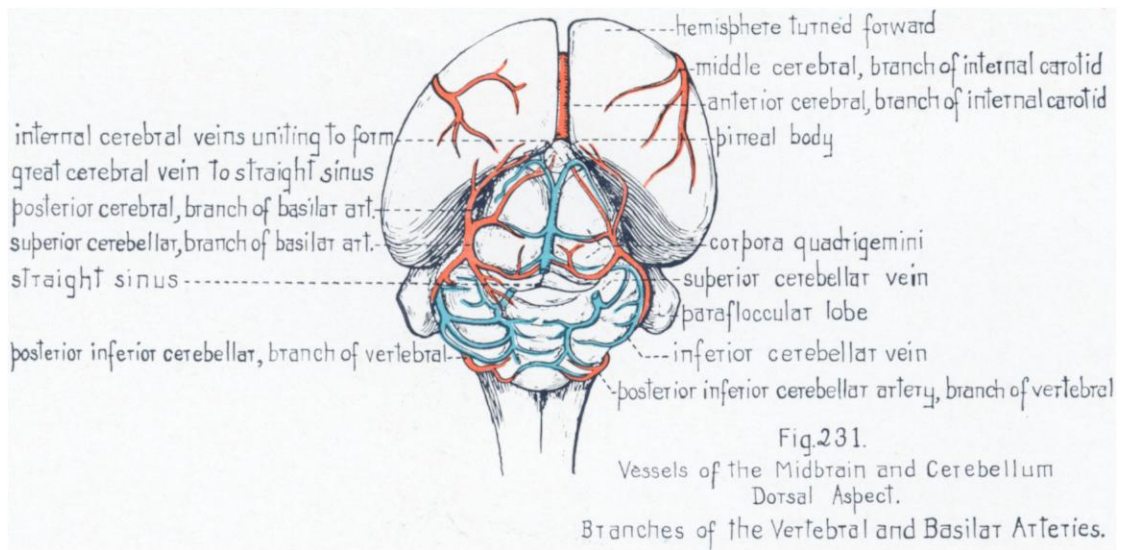

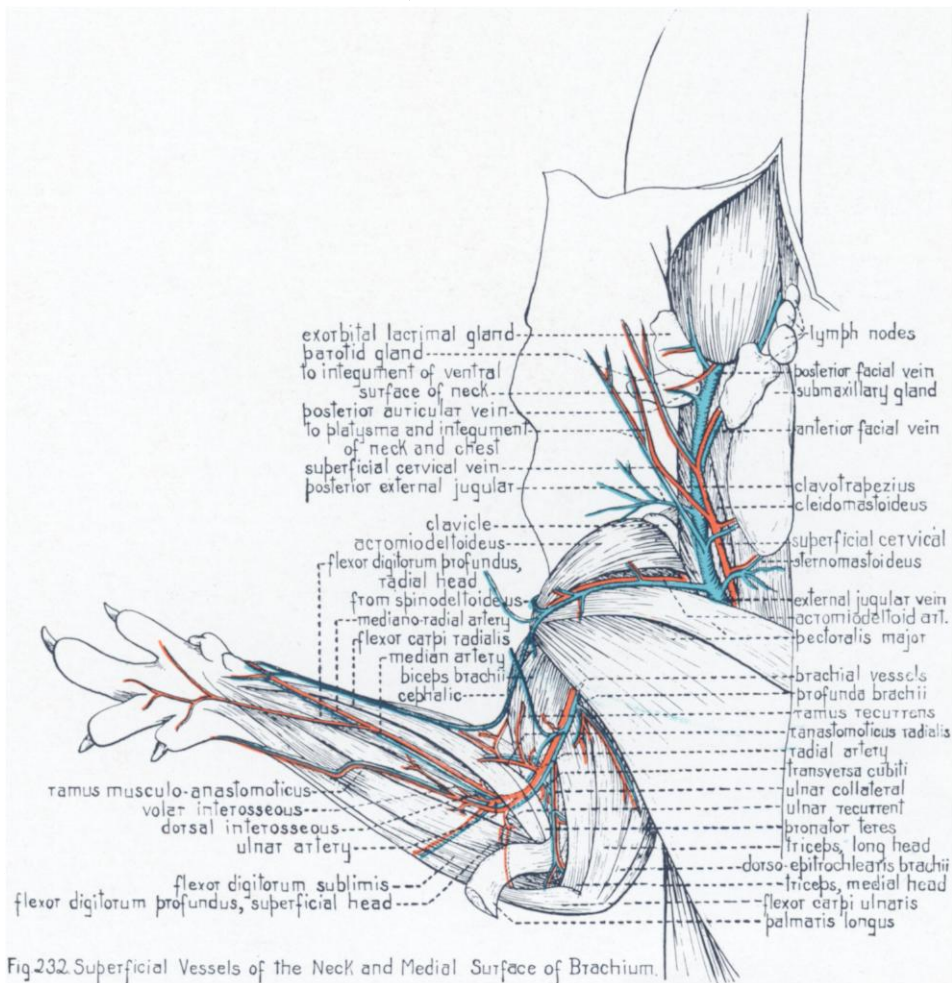

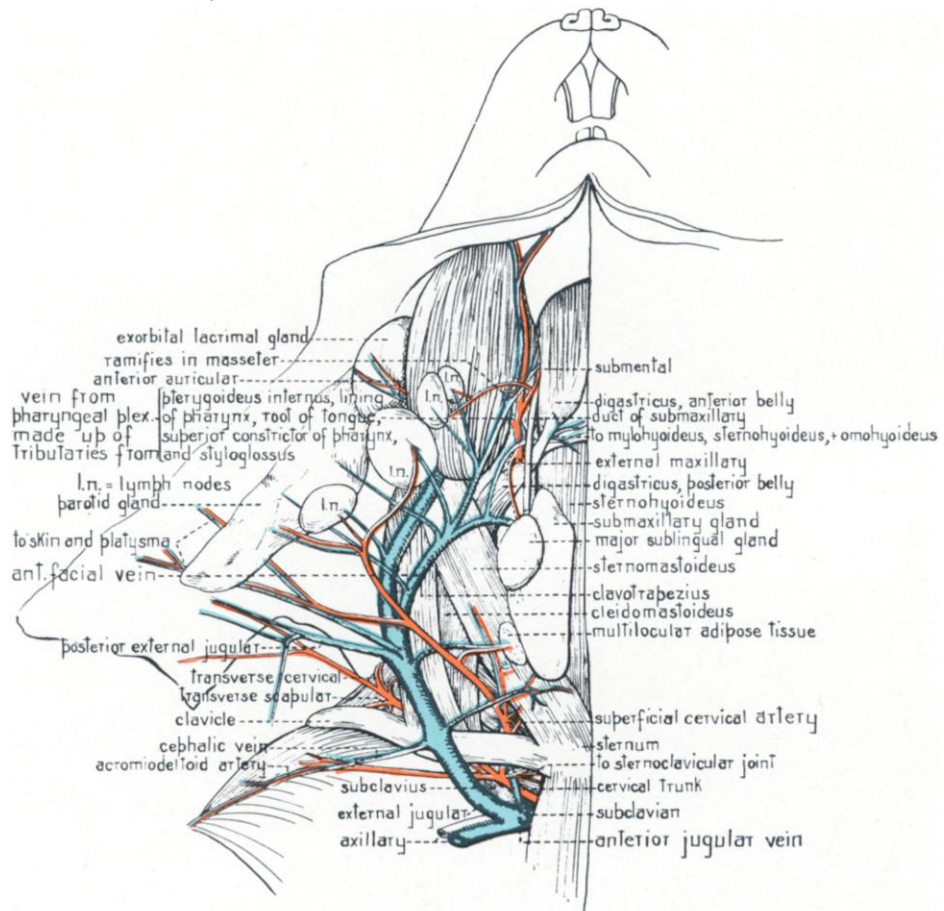

Fig. 233 Superficial Vessels of the Neck. Cervical Trunk.





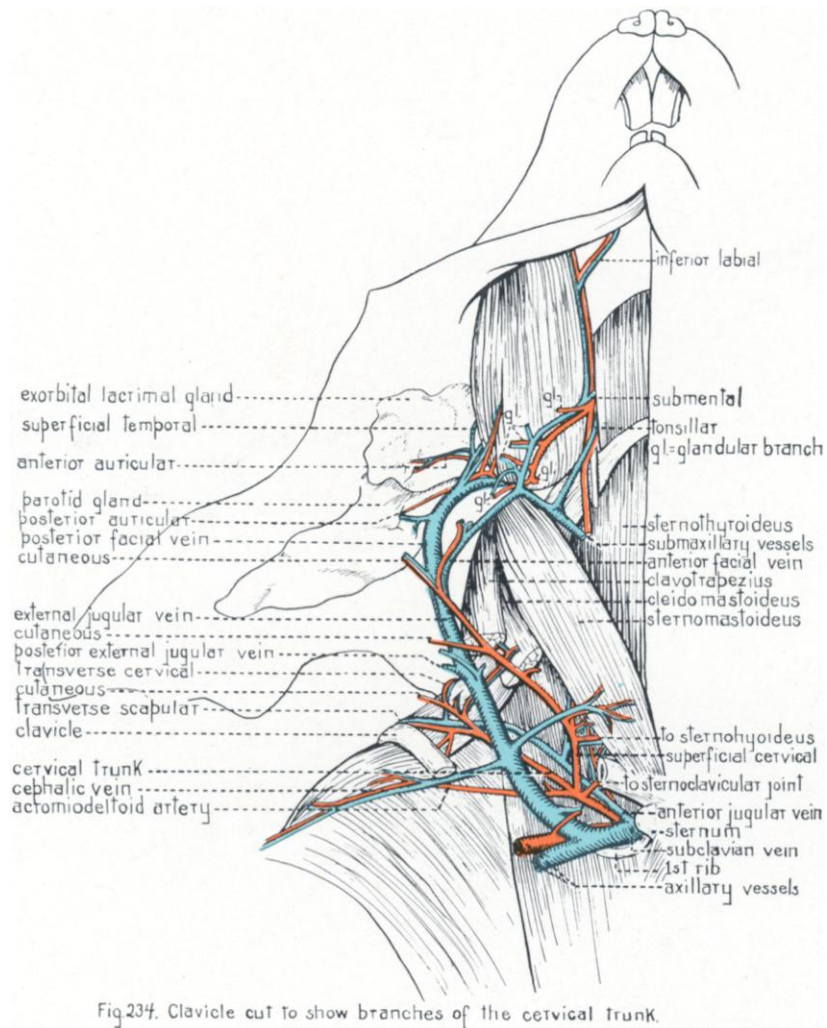

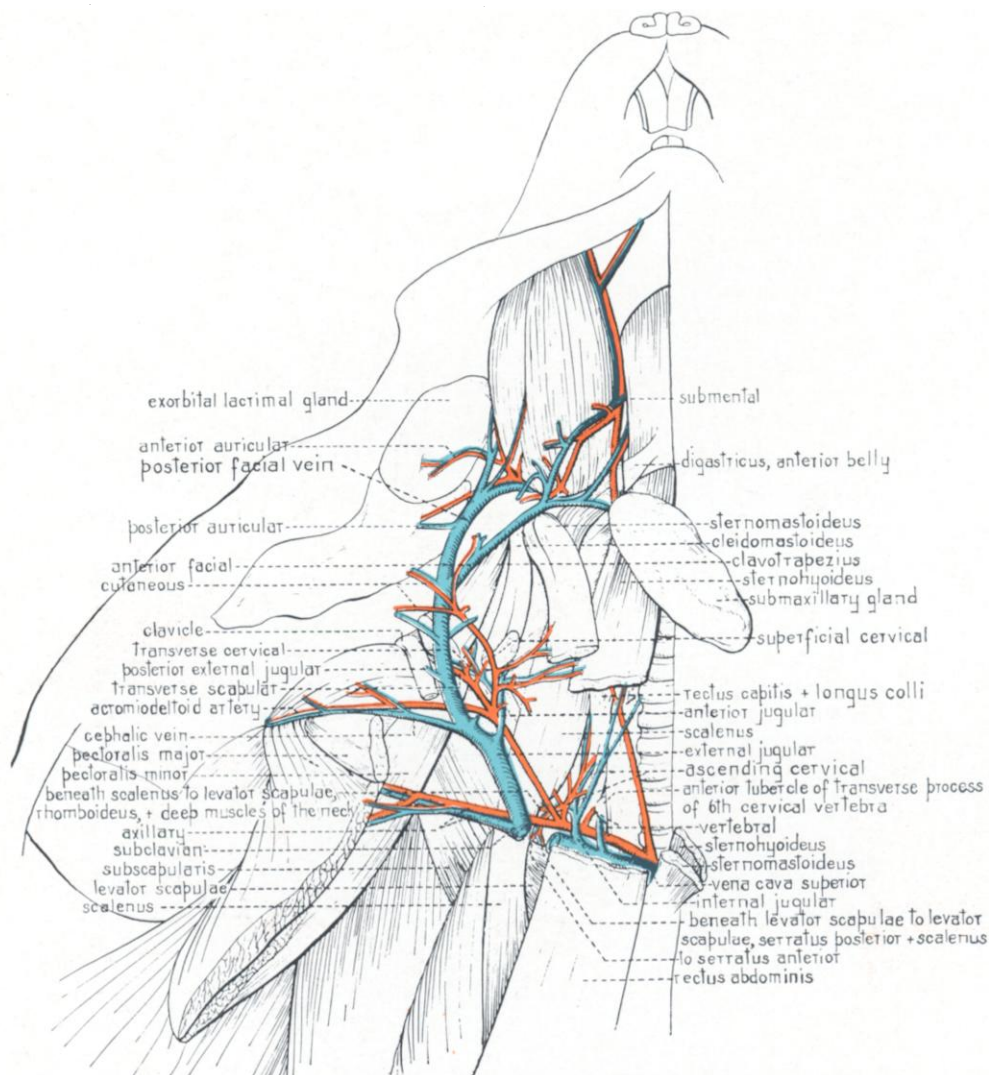

Fig. 235. Branches of Subclavian Artery, Cervical Trunk, and Corresponding Veins.

